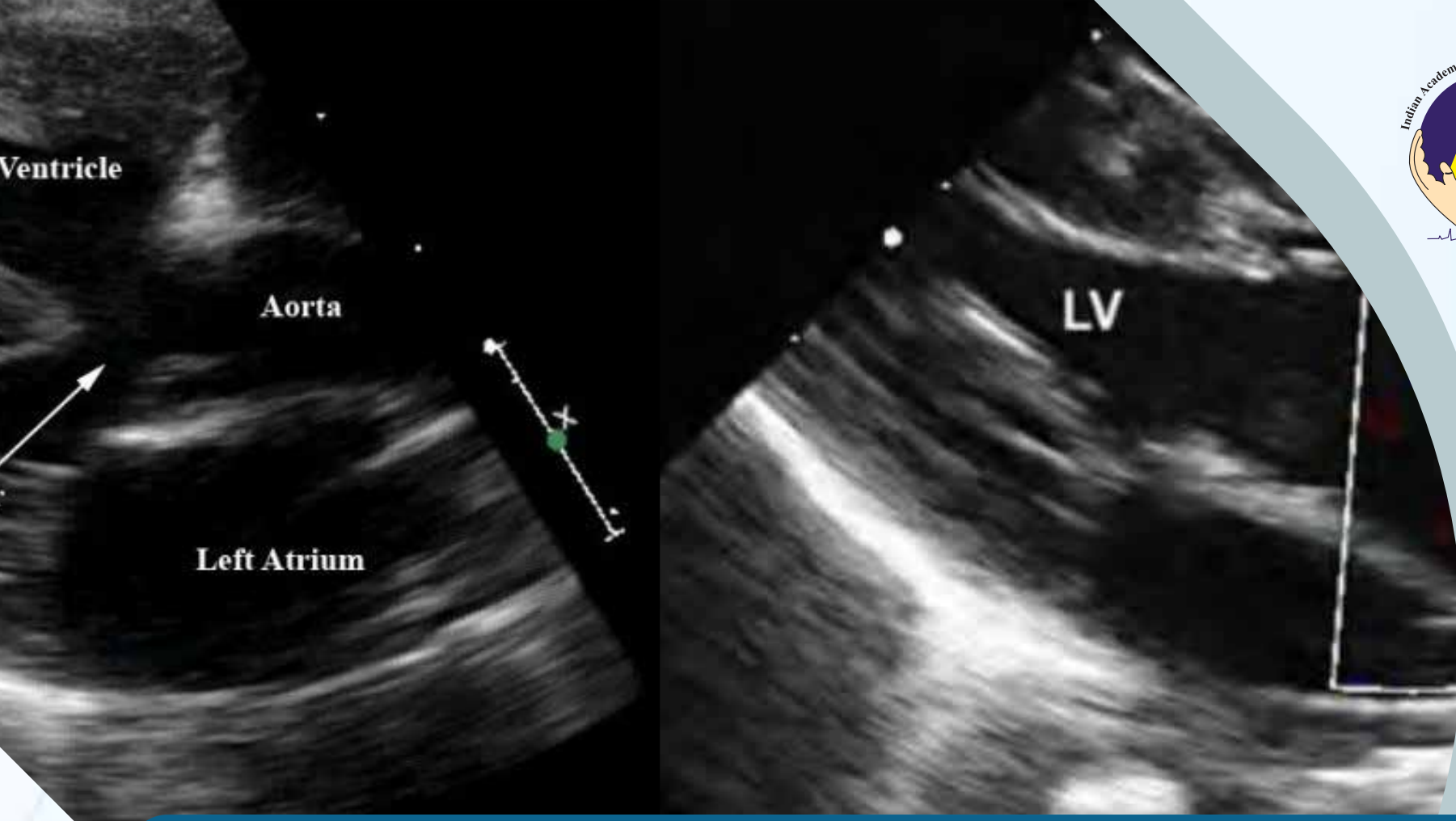




**Indian Academy of
Echocardiography**
Kerala Chapter

IAE Focused Webinar #1 Echo in Cyanotic CHD

Let's learn from each other

  **20TH JUNE**   **5 PM – 9:30 PM**



Keynote Speakers



Dr Zulfikar Ahamed M



Dr R Suresh Kumar



Cash Prize

1st Prize: Rs. 10,000/-

2nd Prize: Rs. 5,000/-



Dr Sajeew C G
President



Dr Prabha Nini Gupta
Vice President



Dr James Thomas
Secretary



Dr Praveen S
Treasurer



Dr Bino Benjamin
Org Secretary

EC Members

Dr Rajan Joseph Manjuran
Permanent Invitee

Dr Johny Joseph
Imm. Past President

Dr Cibu Mathew
Imm. Past Secretary

Dr Abhilash T G

Dr Anil Balachandran

Dr Bino Benjamin

Dr Joby K Thomas

Dr Rajesh K F

Dr Sajan Ahmad Z

Conference Secretariat

Dr. Bino Benjamin

Asso. Prof of Cardiology
Jubilee Mission Medical College
East Fort, Thrissur - 680005

  +91 9447 644 200

  binobenjaminc@gmail.com



Programme Schedule

Time	Topic	Speaker	
5:00 - 5:05 PM	Introduction	Dr C G Sajeev - President, IAE (KC)	
5:05 - 5:10 PM	Briefing of scientific programme	Dr Prabha Nini Gupta Scientific Committee Chairperson	
			Chairpersons
5.10 - 5.45 PM	Case discussion I (4 min presentation + 3 min discussion)		Dr C G Sajeev Dr Cibu Mathew Dr Arun Gopalakrishnan
	1. Two unusual presentations of congenital heart disease with aorto - pulmonary connections - cyanotic and acyanotic	Dr Sai Bhargav GMC, Kannur	
	2. Patent and safe in the womb	Dr Bijesh V Lisie Hospital, Ernakulam	
	3. A rare case of CCHD SVC to LA connection	Dr Muhammad Ameen GMC, Kozhikode	
	4. Trans thoracic echocardiogram is the only imaging you need in a young infant with complex CHD	Dr Mani Ram Krishna & Dr Usha Nandhini R K Hospital, Thanjavur	
	5. A baby with cyanosis	Dr Sanjiv Kumar Kler GMC, Thrissur	
			Chairpersons
5.45- 6.20 PM	Case discussion II (4 min presentation + 3 min discussion)		Dr A George Koshy Dr Mathew Iype Dr Arun Gopalakrishnan
	1. A rare case of prosthetic pulmonary valve thrombosis	Dr Diheiraibe Ndang Lisie Hospital, Ernakulam	
	2. A curious case of pulmonary hypertension	Dr Sundaram C SCTIMST, Thiruvananthapuram	
	3. Neonate with intractable heart failure and cyanosis - look beyond the heart	Dr Gousia Mukhtar SCTIMST, Thiruvananthapuram	
	4. Foetal echo of AV canal defect	Dr Nina Navakumar KIMS Health, Thiruvananthapuram	
	5. An unusual case of pulmonary atresia	Dr Mohamed Raneesh GMC, Kottayam	
			Chairpersons
6.20- 6.45 PM	Keynote Lecture 1 : (20 min talk + 5 min discussion)		Dr K Suresh Dr N Sudhayakumar Dr V L Jayaprakash
	Echo in Tetralogy of Fallot: From foetus to surgeon's table	Dr Zulfikar Ahamed M	

			Chairpersons
6.45 - 7.20 PM	Case discussion III (4 min presentation + 3 min discussion)		Dr K Sunitha Viswanathan Dr Padmaja N P Dr K U Natarajan Dr Edwin Francis
	1. Heart failure in newborns - Two challenging cases	Dr Priya P S Believers Church Medical College, Thiruvalla	
	2. Obstructed supracardiac TAPVC	Dr Anusha Kattula Sri Jayadeva Institute, Bengaluru	
	3. Two cases of cyanotic CHD detected in the prenatal period	Dr Praveen Jayan J P Bharath Hospital, Kottayam	
	4. Contrast echocardiography for interrogation of cyanosis - Two interesting case vignettes	Dr Harikrishnan K N SCTIMST, Thiruvananthapuram	
	5. A case of pyopericardium	Dr Sanjay Raj GMC, Kozhikode	
			Chairpersons
7.20 - 7.45 PM	Keynote Lecture 2: (20 min talk + 5 min discussion)		Dr R Krishnakumar Dr Johny Joseph Dr K S Mohanan Dr Harikrishnan S
	Echo in a cyanotic neonate What, why and how to look for?	Dr R Suresh Kumar	
			Judges
7.45 - 8.55 PM 	 Award Session (4 min presentation + 3 min discussion)		Dr Rajan Joseph Manjuran Dr G Vijayaraghavan Dr S Sivasankaran
	1. Tetralogy of Fallot with a dual tachycardia A MAD and angry heart	Dr Pratheesh George Mathen, Dr Jesu Krupa CMC, Vellore	
	2. A blue baby, now at her crossroads	Dr Arif Mohammed A Dr K Sivaprasad Dr K Sunitha Viswanathan GMC, Thiruvananthapuram	
	3. Dextrocardia with Tricuspid and Pulmonary atresia with single ventricle physiology	Dr Pranay Jambhulkar Dr K S Mohanan TDMC, Alappuzha	
	4. A surprise in a case of PAH	Dr Muhammad Ameen Dr Rajesh G GMC, Kozhikode	
	5. Total anomalous pulmonary venous connection and Total anomalous pulmonary venous drainage - Are they synonymous?	Dr Sai Kiran Kakarla Dr Deepa S Kumar SCTIMST, Thiruvananthapuram	
	6. A window into the mysterious connections of the heart	Dr Lydia James George Dr Lakshmy S SAT Hospital Thiruvananthapuram	

	7. The Avatar of an ASD	Dr Annu Jose, Dr Bijesh V Dr Edwin Francis Lisie Hospital, Ernakulam	
	8. Segmental approach to cardiac diagnosis - A prenatal case scenario	Dr Sujatha Alawani Dr Balu Vaidyanathan AIMS, Cochin	
	9. A female with a five chambered heart	Dr Bhushan Kantale Dr K Jayaprakash GMC, Kottayam	
	10. A meander in the heart	Dr Nabeel Faisal V Dr Renu Kurup Dr Remadevi KS Aster MIMS, Kozhikode	
			Chairpersons
8.55 - 9.30 PM	Case discussion IV (4 min presentation + 3 min discussion)		Dr K Venugopal Dr K Sivaprasad Dr Rajesh G Dr Balu Vaidyanathan
	1. Obstructive cardiac TAPVC - Devil is in the detail	Dr Vasudev Aster Ramesh Hospital, Vijayawada, AP	
	2. A curious case of reverse differential cyanosis	Dr Achyudhananda Govindan S GMC, Kozhikode	
	3. When two rarities come together	Dr Satish Mohanty AIMS, Cochin	
	4. Prenatal diagnosis of TOF and its variants	Dr Brinda Sabu KIMS Health, Thiruvananthapuram	
	5. A case of ruptured SOV into RVOT	Dr Arun Pratap TDMC, Alappuzha	
9:30 PM	Vote of thanks	Dr Bino Benjamin - Organising Secretary	